

HPV-p16 as Major Etiological Agent in Causation of Oral Squamous Cell Carcinoma

Mankita Brupta

Department of Pathology, Bharati Vidyapeeth Medical College, Pune, Maharashtra, India

Abstract: According to recent WHO 2020 statistics Oral cancers ranked as 13th most common cancer worldwide. The global incidence of cancers of the lip and oral cavity is estimated to be 3, 77, 713 new cases and 1, 77, 757 deaths in 2020. ^[1] Oral cancer is more common in men and in older people, more deadly in men compared to women and it varies strongly by socio-economic circumstances and it is 20 per 100000 population that makes 30% of overall cancers in India. ^[1] Multiple studies have been published stating tobacco and betel nut chewing, smoking, alcohol consumption as major etiological factor in causation of Oral squamous cell carcinoma (OSCC). This is multifactorial from which we focussed on our aim to establish Human Papilloma Virus (HPV)-p16 as one of the major etiological agent in the causation of OSCC. Hence this study includes three hierarchical molecular marker p16-a molecular marker for HPV, Epidermal Growth Factor Receptor (EGFR) as pathway activator, and Ki67 as cellular proliferation factor. ^[2] This observational study included 78 cases of both biopsies and resection specimens and studied various other parameters like age, gender, presentation of lesion, site distribution, histomorphological spectrum and complete TNM staging and stage grouping for 31 resection cases. All mentioned parameters are then correlated with the so said IHC markers-p16, EGFR and Ki67 and results were analyzed and concluded.

Keywords: Oral squamous cell carcinoma, Immunohistochemistry, p16, HPV

1. Introduction

The Pathogenesis of OSCC is multifactorial in which exogenous agents like high risk HPV are implicated. HPV positive related oncogenes – oncoproteins, inactivation of tumor suppressor protein's, activation of cyclins, inhibition of apoptosis and continued cellular senescence. The corresponding oncogenes of GFR remain active beyond normal regulatory mechanism of which EGFR is prototype. Increased nuclear transcription marker is one of the hallmarks of cancers reflecting increased mitotic activity.

2. Material and Methods

This was an observational study that includes 74 cases of oral squamous cell carcinoma. Rest 04 cases were of hyperplasia and dysplasia. Both resection specimens and biopsies are included. The blocks from archive was retrieved for retrospective cases. The tissue were processed for paraffin blocks. For freshly cut tissue appropriate sections were selected for Hematoxylin and eosin stain. Further the tissue sections were processed for specific immunohistochemistry using Peroxidase-Antiperoxidase method. The antibodies used were as follows:-

- p16 (MX-007)
- EGFR (EP22)
- Ki67 (SP6)

The collected data were coded and entered into a Microsoft Excel sheet. The data were analyzed using SPSS (Statistical Package for social sciences) version 260 software. The results were presented in a graphical and tabular format. P16 grading was carried out according to cytoplasmic and nuclear staining intensity and graded as 0 for Negative staining, 1+ for 1%-25% positivity, 2+ for 26%-50% positivity, 3+ for 51%-75% positivity and 4+ for 76%-100% positivity. EGFR scoring was assessed for the proportion of cells showing positive staining and was graded as 0 for negative staining, 1+ for weak staining, 2+ for moderate

staining and 3+ for strong staining. The intensity was scored as 0-negative staining, 1 for 50% positive staining. The above two scores were added and were given final scores as 0 for no staining, 1-2 for weak expression, 3-4 for moderate expression and 5-6 for strong staining. Ki67 proliferation index was calculated as the number of positive cells divided by total number of cells multiplied by 100 in tumor hotspot areas. Then the mean labelling index and one standard deviation was calculated and recorded.

3. Results

Table 1: Age and Gender distribution. The mean age of all the patients was 54.32 ± 13.52 years, ranging between 22 to 85 years

Age	Male	Female	n (%)
<=50	14	13	27 (41%)
>50	39	12	51 (59%)
Total	53 (67.9%)	25 (32.1%)	78 (100.0%)

Table 2: Site distribution. The commonest site of lesion was posterior GBS in 25 (32.0%) cases, followed by cheek mucosa in 23 (29.5%), anterior GBS in 21 (26.9%), retromolar area in 6 (7.6%) and tongue with 3 (3.8%) cases

Site	No. of cases	percentage %
Cheek mucosa	23	29.5
Retromolar area	06	7.6
Ant GBS	21	26.9
Post GBS	25	32.0
Tongue	03	3.8
Total	78	100.0

Table 3: Histomorphological distribution. There were only 3 cases (3.8%) of hyperplasia and 1 case (1.3%) of moderate dysplasia. All the remaining 74 cases were of squamous cell carcinomas (SCC). The histopathological classification showed 4 (5.2%) cases of acantholytic type SCC, 2 (2.5%) cases of verrucous type SCC and only 1 (1.3%) case of spindle cell type of SCC. The large majority i. e. 67 cases of 78 (85.8%) cases of conventional squamous cell carcinomas

showed non keratinizing pattern of SCC. The histopathological grading of these 74 cases of SCC revealed that majority of the cases i. e.45 (57.6%) of the patients had moderately differentiated carcinoma, followed by well differentiated carcinoma in 28 cases (35.8%), and 1 case (1.3%) showed poorly differentiated carcinoma.

Histomorphological diagnosis	No. of cases	percentage %
Hyperplasia	03	3.8%
Dysplasia	01	1.3%
SCC-conventional	67	85.8%
Acantholytic SCC	04	5.2%
Verrucous SCC	02	2.5%
Spindled SCC	01	1.3%
Total	78	100.0%

Table 4: The T stage for TNM staging according to CAP protocol is shown here. The tumor size along with depth of invasion was taken into account for final T staging when T2 (size >2 to <=4 cm with DOI <=10 mm or <= 2cm with DOI > 5mm) showed majority of cases i. e.09 (29.1%) cases followed by T4a (Size >4cm with DOI >10mm or invasion into adjacent structures) i. e.08 (25.8%) followed by, T1 (size<=2 cm with DOI <=5 mm) showed 07 (22.5%) cases and T3 (size >2 to <=4 cm with DOI >10 mm or > 4cm with DOI <=10mm) showed 05 (16.2%) cases and T4b showed least number of cases i. e.02 (6.4%).

Tumorsize (cm) and DOI (mm)	No. of cases	Percentage %
T1= <=2/<=5	07	22.5
T2= >2 to<=4/ <=10 or <=2/ >5	09	29.1
T3= >2 to <=4/ >10 or >4/ <=10	05	16.2
T4a = >4/ >10 or invasion into adjacent structures	08	25.8
T4b= very advanced local disease	02	6.4
Total	31	100.0

Table 5: Nodal status. No regional lymph node metastasis (N0) was reported in the majority of cases (21 (67.7%)),4 (12.9%) cases showed nodal metastasis in 1-3 regional

ipsilateral nodes (N1) and 4-6 regional nodes (N2) each. Only 2 (2.7%) cases showed involvement of more than 7 regional nodes (N3)

Nodal Status	No. of Cases	Percentage %
N0	21	67.7
N1	04	12.9
N2	04	12.9
N3	02	6.5
Total	31	100

Table 6: Stage grouping table. The group staging for 31 resection cases was carried out according to TNM classification and it showed, 03 (9.7%) cases were of stage I, 09 (29.0%) cases of stage II, 04 (12.9%) cases of stage III followed by majority of cases i. e.11 (35.5%) cases of stage IVA and 04 (12.9%) cases of stage IVB

Stage Grouping	No. of cases	Percentage %
I (T1N0M0)	03	9.7
II (T2N0M0)	09	29.0
III (T1-T2-T3, N1, M0)	04	12.9
IVA (T4a, N0, M0 or N1, M0)	04	35.5
(T1-T4a, N2, M0)	07	
IVB (T4b, any N, M0)	02	12.9
(Any T, N3, M0)	02	
TOTAL	31	100.0

Table 7: p16 staining intensity.26 out of 78 (33.3%) cases showed positivity for p16, while 52 out of 78 cases (66.7%) showed negative staining.14 cases out of 31 cases of resections (45.1%) were positive and 12 out of 47 (25.5%) cases of biopsies were positive. The distribution of cases as per intensity of expression was 1+ in 18 (69.2%) cases, and 2+ and 3+ in 4 (15.4%) cases each. Majority of the cases were negative for p16 stain, and none of the cases showed p16 expression of 4+.

Staining intensity	No. of cases	Percentage %
1+	18	69.2
2+	04	15.4
3+	04	15.4
Total	26	100

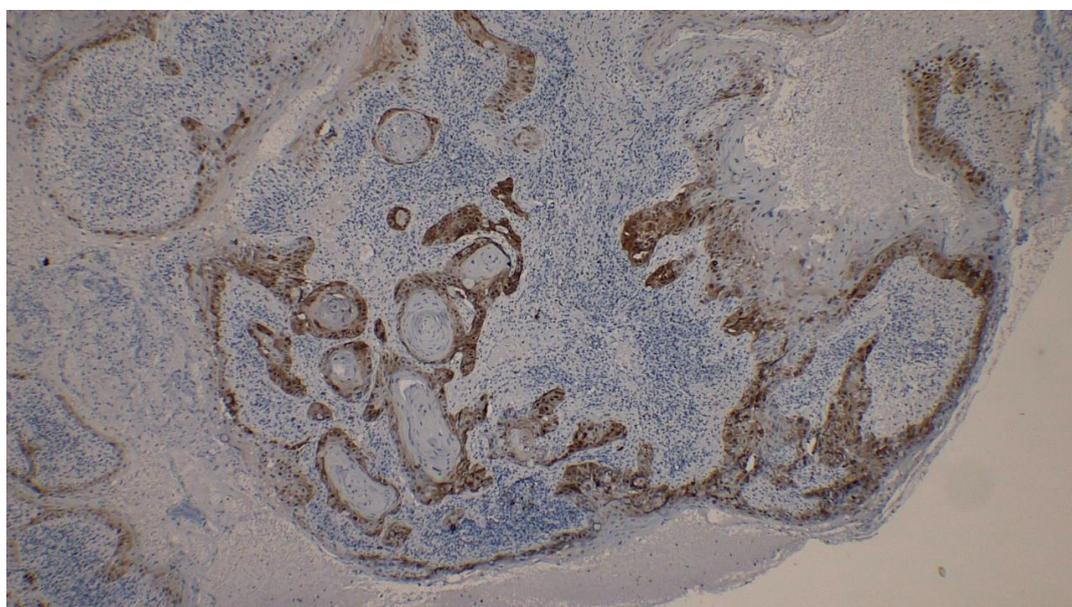

Image 1: p16 stain showing 3+ expression.

Table 8: Site correlation with p16 staining. p16 expression was correlated with the sites of the lesions as given in Table 17. Maximum expression of p16 was seen in cases from the posterior GBS in 15 (57.6%) cases followed by 7 (26.9%) cases in cheek mucosa, 2 (7.6%) cases of retromolar area, and 1 (3.8%) case each at anterior GBS and tongue

Site	No. of cases	percentage %
Cheek mucosa	07	26.9
Retromolar area	02	7.6
Anterior GBS	01	3.8
Posterior GBS	15	57.6
Tongue	01	3.8
Total	26	100

Table 9: p16 expression was correlated with histology and differentiation as given. Of which 2 out of 3 (66.6%) cases of hyperplasia and the only (100.0%) case of dysplasia were p16 positive. 15 cases (33.3%) of moderately differentiated carcinomas showed p16 expression, followed by 8 cases (28.5%) of well differentiated carcinoma. The only poorly differentiated carcinoma was p16 negative

Histology	P16 positive Cases	P16 negative cases	Frequency %
Hyperplasia	02	01	66.6
Dysplasia	01	00	100.0
Well differentiated Carcinoma	08	20	28.5
Moderately differentiated Carcinoma	15	30	33.3
Poorly differentiated Carcinoma	00	01	00.0
Total	26	52	100.0

Table 10: Correlation of differentiation of carcinomas with intensity of p16 expression. The intensities of p16 expression was 2+ in one case of dysplasia and 3+ in both the cases of hyperplasia. 18 out of 23 cases of oral SCC showed 1+ intensities of expression. 12 out of 15 (80.0%) cases were moderately differentiated carcinomas, followed

by 06 out of 08 (75.0%) cases of well differentiated carcinoma and poorly differentiated carcinoma showed no staining

Histology	1+ positive p16 cases	2+ positive p16 cases	3+ positive p16 cases	Total no. of cases (percentage %)
WD	06	02	00	08 (34.7%)
MD	12	01	02	15 (65.3%)
PD	00	00	00	00 (0.00)
Total	18	03	02	23 (100.0%)

Table 11: p16 correlation with stage group. p16 expression was shown by stage I in which 2 out of 3 cases (66.6%) showed 1+ expression, Stage II showed 5 out of 9 cases (55.5%) with positive expression, of which 4 cases showed 1+ expression. In stage IVA, 5 out of 11 cases (45.5%) showed positive expression of which 3 cases showed 1+ expression. Stage IVB showed 2 out of 4 cases (50.0%) all of which showed 2+ expression and none of the 4 cases of stage III showed any p16 expression

Stage group	Negative	P16 1+	P16 2+	Total
I	01	02	00	03
II	04	04	01	09
III	04	00	00	04
IVA	06	03	02	11
IVB	02	00	02	04
Total	17	09	05	31

Table 12: Ki67 labelling index. Out of 78 cases, 34 (43.7%) showed intermediate expression (16 to 30%) followed by 24 (30.7%) cases with Ki67 expression of $\geq 30\%$ i. e. high grade, and 20 (25.6%) patients showed low grade of expression i. e. $\leq 15\%$

Grade	No. of cases	Percentage %
Low ($\leq 15\%$)	20	25.6
Intermediate (16-30%)	34	43.7
High ($\geq 30\%$)	24	30.7
Total	78	100

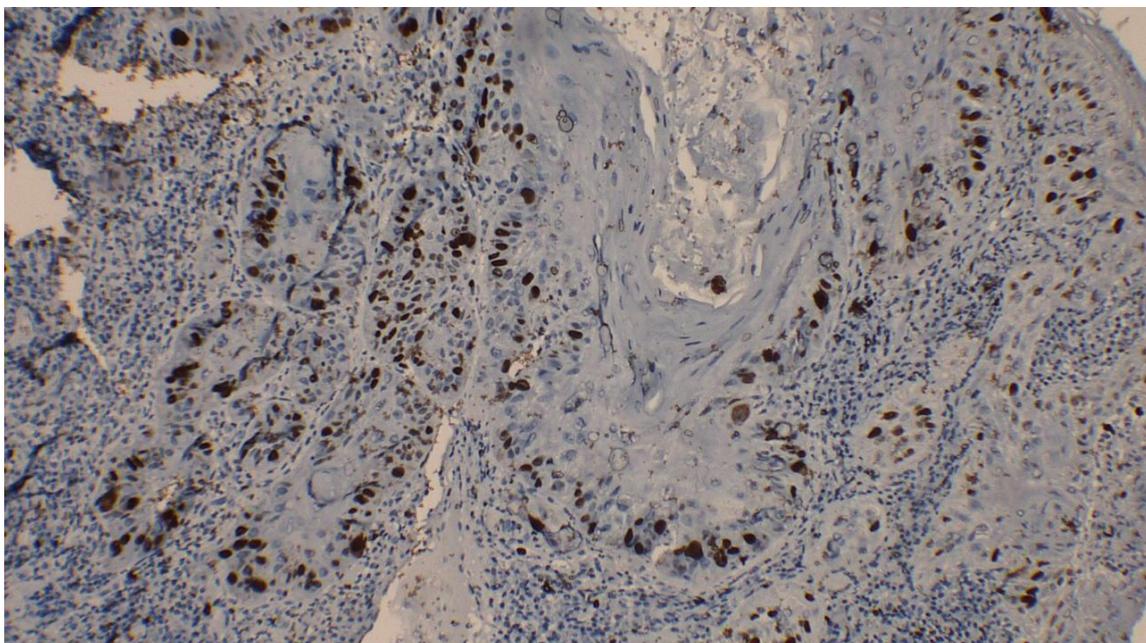

Image 2: Ki 67 showing high grade expression

Table 13: Ki67 expression correlated with the site. The majority of cases was from posterior GBS i. e. 25 out of 78 cases (32.2%) of which 13 cases (52.0%) showed high Ki67 index, followed by cheek mucosa showed 23 cases (29.5%) of which 13 cases (56.5%) showed intermediate positivity, anterior GBS showed 21 cases (26.9%) of which 11 cases (52.3%) showed intermediate positivity.

Site	Low	Intermediate	High	Total
Cheek mucosa	05	13	05	23 (29.5%)
Retromolar area	03	02	01	06 (7.6%)
Ant GBS	05	11	05	21 (26.9%)
Post GBS	04	08	13	25 (32.2%)
Lower lip	03	00	00	03 (3.8%)
Total	20	34	24	78 (100.0%)

Table 14: Correlation of Ki67 expression with differentiation. 16 cases out of 45 (35.5%) of moderately differentiated carcinomas and 16 out of 28 cases (57.1%) cases of well differentiated carcinomas showed intermediate Ki67 expression. Moderately differentiated carcinomas show more or less the same number of cases in all three. The only cases of dysplasia and poorly differentiated carcinoma showed high Ki67 expression.

Histology	Low Ki67	Intermediate Ki67	High Ki67	Total
Hyperplasia	01	02	00	03 (3.8%)
Dysplasia	00	0	01	01 (1.2%)
Well differentiated Carcinoma	05	16	07	28 (35.8%)
Moderately differentiated Carcinoma	14	16	15	45 (57.6%)
Poorly differentiated Carcinoma	00	00	01	01 (1.2%)
Total	20	34	24	78 (100.0%)

Table 15: Ki67 index correlation with stage group. Stage IVA showed 11 out of 31 cases (35.4%) of which 9 (82%) cases showed intermediate Ki67 expression, followed by 9 out of 31 cases (29.0%) in Stage II of which 5 cases (55.5%) cases showed high Ki67 expression. Stage III and Stage IVB showed 4 cases (13.0%) of which all 4 cases of stage IVB showed high Ki67 expression while 3 out of 4 cases (75.0%) showed intermediate Ki67 expression. All 3 cases of stage I showed intermediate Ki 67 expression

Stage Group	Cases showing low Ki67	Cases showing intermediate Ki67	Cases showing high Ki67	TOTAL (%)
I	00	03	00	03 (9.6%)
II	03	01	05	09 (29.0%)
III	00	03	01	04 (13.0%)
IVA	00	09	02	11 (35.4%)
IVB	00	00	04	04 (13.0%)
Total	03	16	12	31 (100.0%)

Table 16: The distribution of patients as per grading calculated by adding the group grade of both intensity and distribution of stained cells. 48 (78.2%) out of 78 cases showed strong positive EGFR while 23 (29.6%) cases showed moderate expression. Only 7 (8.9%) cases showed weak expression.

EGFR expression	No. of cases	Percentage %
1-2 (weak)	07	8.9
3-4 (moderate)	23	29.6
5-6 (strong)	48	61.5
Total 78		100.0

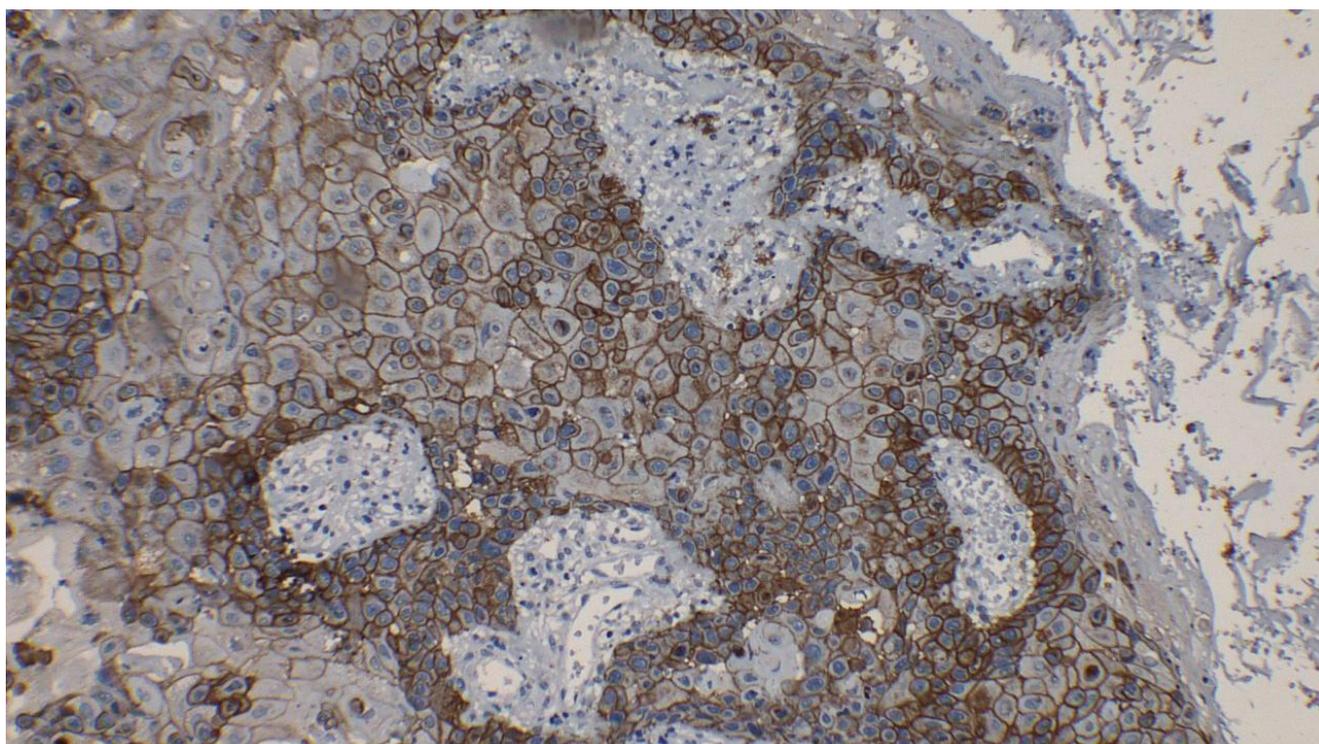

Image 3: Strong cytoplasmic and membranous EGFR expression.

Table 17: The association between site of lesion and expression of EGFR. Majority of the cases, 15 cases out of 25 cases (60.0%) in posterior GBS showed strong expression. While 17 cases out of 23 cases (73.9%) in cheek mucosa showed strong expression. 13 cases out of 21 cases (61.9%) of anterior GBS showed strong expression.

Site	Weak expression	Moderate expression	Strong expression	Total (%)
Cheek mucosa	04	02	17	23 (29.5)
Retromolar area	03	00	03	06 (7.6)
Ant GBS	00	08	13	21 (26.9)
Post GBS	00	10	15	25 (32.0)
Tongue	00	03	00	03 (3.8)
Total	07	23	48	78 (100.0)

Table 18: EGFR grading in histologically differentiated cases is shown. 37 of 45 cases (82.2%) of moderately differentiated carcinomas showed strong EGFR expression. 25 of 28 cases of well differentiated carcinomas showed moderate and strong EGFR expression. Rest all cases showed almost similar EGFR expression. Moderate expression is seen maximum in well differentiated carcinomas cases i. e. 14 out of 23 cases (60.8%) and strong expression was seen maximum in moderately differentiated carcinomas i. e. 37 out of 48 cases (77.1%).

Histology	Weak expression	Moderate expression	Strong expression	Total (%)
H	02	01	00	03 (3.8)
D	00	01	00	01 (1.4)
WD	03	14	11	28 (35.8)
MD	01	07	37	45 (57.6)
PD	01	00	00	01 (1.4)
TOTAL	07	23	48	78 (100.0)

Table 19: Correlation of EGFR grade with stage group is shown. 17 of 31 cases (54.8%) showed strong EGFR expression (5-6) followed by intermediate EGFR expression (3-4) in 11 (35.6%) cases and only 3 cases (9.6%) showed weak EGFR expression (1-2). Strong expression was seen in 8 out of 11 cases of IVA. Moderate expression is seen in 5 out of 9 cases (55.5%) in stage II.

Stage group	Weak expression	Moderate expression	Strong expression	Total (%)
I	00	02	01	03 (9.6)
II	01	05	03	09 (29.0)
III	00	01	03	04 (13.0)
IVA	01	02	08	11 (35.4)
IVB	01	01	02	04 (13.0)
Total	03 (9.6%)	11 (35.6%)	17 (54.8%)	31 (100.0)

EGFR IHC:

- 91.1% showed moderate and strong EGFR expression
- 82.2% cases of moderately differentiated carcinoma showed strong EGFR expression.
- Moderate and strong expression of EGFR was seen most commonly in Stage Group IVA and Stage Group II

Ki67 IHC:

- 43.7% of all cases showed intermediate grade Ki67 LI's, followed by 30.7% with high grade.
- Maximum high and intermediate Ki67 expression was seen in MDSCC (39.7%) cases
- 35.4% cases of intermediate or high Ki67 LI was seen in Stage Group IVA followed by Stage Group II

4. Discussion

HPV enables over expression of p16 acting through inactivation of p53 and RB pathways. We found this in 31% cases. Pathak et al. stated for other cases, hypermethylation of the p16 promoter is likely cause of accumulation of p16 protein in cells. Pathak A et al found 54% cases with 2+ and 3+ but the staining intensity was low (1+ only) in most of our cases. [2, 6] Limited correlation in literature on relation with differentiation and stage group. We found maximum correlation with MD SCC and with Stage groups IVA & II. The mean Ki67 LI was 34.62 in this study vs 42.87% (Takkem et al) and 39.45% (Dwivedi et al). [3, 4] Intermediate and high expressions seen maximum in stage group IVA (35%) and MD SCC (42%) cases, suggesting a better correlation with differentiation rather than stage group. Grandis JR et al. have shown a high positive EGFR staining rate (92.3%) vs 91% in this study, with 63.4% of all cases exhibiting strong EGFR expression vs 61% in this study. [5] p16 positivity showed good correlation with moderate and strong EGFR expression and intermediate and high Ki67 LI's. May suggest that p16 positive OSCC act through EGFR/TRK pathway activation leading to increased rate of proliferation which is why EGFR and Ki67 is also important.

5. Conclusion

The three influences-etioloical factor (p16/ HR HPV), EGFR (TRK activation) and Ki67 (proliferative rate). HPV infection plays a role in the pathogenesis of OSCC as shown by p16 surrogate expression in 31% cases. HPV causes activation of EGFR which in turn causes increased TRK activation resulting into RAS activation and in turn causes increased transcription and cellular proliferation which is evident as increased expression of EGFR and Ki67 in this study.

References

- [1] World Health Organization. The Global Status Report on Oral Health 2022. Geneva: World Health Organization; 2022. <https://www.who.int/team/noncommunicable-diseases/global-status-report-on-oral-health-2022/>
- [2] Pathak A, Singh M, Agarwal A, Amit S. Determination of p16 overexpression as an indicator of human papillomavirus infection in oral dysplasia and carcinoma. Indian J Dent Res 2017; 28: 418-23
- [3] Takkem A, Barakat C, Zakaraia S, Zaid K, Najmeh J, Ayoub M et al. Ki-67 Prognostic Value in Different Histological Grades of Oral Epithelial Dysplasia and Oral Squamous Cell Carcinoma. Asian Pac J Cancer Prev. 2018 Nov 29; 19 (11): 3279-3286.
- [4] Dwivedi N, Chandra S, Kashyap B, Raj V, Agarwal A. Suprabasal expression of Ki-67 as a marker for the severity of oral epithelial dysplasia and oral squamous cell carcinoma. Contemp Clin Dent 2013; 4: 7-12
- [5] Hiraishi Y, Wada T, Nakatani K, Negoro K, Fujita S. Immunohistochemical expression of EGFR and p-EGFR in oral squamous cell carcinomas. Pathol. Oncol. Res. 2006; 12: 87-91.

- [6] Putti T C, To K F, Hsu H C, Chan A T C, Lai G M, Tse G, Lee Y S, Whang-Peng J, Millward M, Lin L, Lin X & Lee C S (2002) *Histopathology* 41, 144–151.